Letters to the Editor



Re: Liu KC, Yang SK, Ou BR, et al. Using **Percutaneous Endoscopic Outside-In Technique** to Treat Selected Patients with Refractory **Discogenic Low Back Pain**

TO THE EDITOR:

We read with interest the article "Using percutaneous endoscopic outside-in technique to treat selected patients with refractory discogenic low back pain" by Liu et al (1). The authors presented a prospective study to evaluate the clinical results of percutaneous endoscopic treatment for annular tear in selected patients with discogenic low back pain by using the outsidein technique. After the provocative discography and transforaminal epidural injection test, the 24 patients underwent percutaneous endoscopic discectomy and thermal annuloplasty via a transforaminal or interlaminar approach.

The methylene blue was only used in patients who received the transforaminal endoscopic surgeries. In patients who underwent interlaminar surgeries, the methylene blue was not utilized. The authors noted that the torn lesion on the annulus fibrosus was bulging, loose, and covered with vessels and red granulation tissues. For the patients whose surgeries did not use methylene blue, the location of torn lesion was judged subjectively. That explained why a tremendous amount of disc material was removed (Fig. 1). We consider that the methylene blue can be injected simultaneously with the discography to facilitate the secondary interlaminar surgery. Additionally, if the methylene blue is injected simultaneously with the discography before the interlaminar or transforaminal surgeries, that will result in the nucleus pulposus and the displaced fragment being dyed blue, allowing the torn annulus to be easily and accurately located under the endscope. However, the previous discography can induce the iatrogenic annular tear. Since the inside disc material is also dyed blue, if the discectomy and annuloplasty are performed under the guidance of blue stain, the real annular tear can be missed or not tackled thoroughly, impairing the clini-

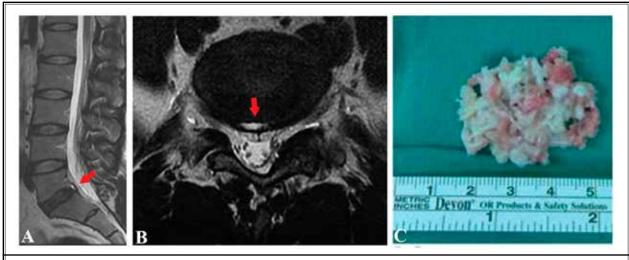

Fig. 1. Preoperative sagittal T2-weighted sagittal (Panel A) and axial (Panel B) magnetic resonance imaging (MRI) showed that a small high-intensity zone (arrow) was obvious on the posterior area of the L5/S1 disc. However, a tremendous amount of disc material was removed (Panel C).

cal outcome. We recommend that the discography be performed at the side opposite to the designed surgical approach.

Jun-Song Yang, MD¹
Department of Spine Surgery
Honghui Hospital
Xi'an Jiaotong University
No. 76 Nanguo Road
Xi'an, Shaanxi, 710054, China

Kai-Xuan Liu, MD Atlantic Spine Center West Orange, NJ, USA

Praveen Kadimcherla, MD Atlantic Spine Center West Orange, NJ, USA

Hao Chen, MD Honghui Hospital Xi'an Jiaotong University No. 76 Nanguo Road Xi'an, Shaanxi, 710054, China

Ji-Jun Liu, MD Honghui Hospital Xi'an Jiaotong University No. 76 Nanguo Road Xi'an, Shaanxi, 710054, China Peng Liu, MD Department of Spine Surgery Honghui Hospital Xi'an Jiaotong University No. 76 Nanguo Road Xi'an, Shaanxi, 710054, China

Tuan-Jiang Liu, MD
Department of Spine Surgery
Honghui Hospital
Xi'an Jiaotong University
No. 76 Nanguo Road
Xi'an, Shaanxi, 710054, China

Ding-Jun Hao, MD
Department of Spine Surgery
Honghui Hospital
Xi'an Jiaotong University
No. 76 Nanguo Road
Xi'an, Shaanxi, 710054, China
E-mail: dingjun.hao@qq.com

REFERENCES

 Liu KC, Yang SK, Ou BR, et al. Using percutaneous endoscopic outside-in technique to treat selected patients with refractory discogenic low back pain. Pain Physician 2019; 22:187-198.