Randomized Trial

Randomized Controlled Study of Percutaneous Epidural Neuroplasty Using Racz Catheter and Epidural Steroid Injection in Cervical Disc Disease

Guy Yeul Ji, MD¹, Chang Hyun Oh, MD, PhD², Keun Su Won, MD, PhD³, In Bo Han, MD, PhD³, Yoon Ha, MD, PhD¹, Dong Ah Shin, MD, PhD¹, and Keung Nyun Kim, MD, PhD¹

From: 'Department of Neurosurgery, Spine and Spinal Cord Research Institute, Yonsei University College of Medicine, Seoul, Korea; 'Department of Neurosurgery, Guro Teun Teun Hospital, Seoul, Korea; 'Department of Neurosurgery, CHA University, Bundang CHA Medical Center, Sungnam, Korea

Address Correspondence:
Dong Ah Shin, MD, PhD,
Department of Neurosurgery,
Yonsei University College of
Medicine
50, Yonsei-ro, Seodaemun-gu,
Seoul 120-752, Korea
E-mail: shindongah@me.com

Disclaimer: C.H.O and G.Y.J contributed equally and should be considered as co-first authors. The authors declare that they have no proprietary, commercial, or financial interests that could be construed to have inappropriately influenced this study. This study has not been presented in part elsewhere.

Manuscript received: 01-27-2015 Revised manuscript received: 07-29-2015 Accepted for publication: 08-11-2015

Free full manuscript: www.painphysicianjournal.com

Background: The efficacy of lumbar percutaneous epidural neuroplasty (PEN) as a minimally invasive technique has been relatively well investigated, but the clinical effectiveness of cervical PEN (C-PEN) has yet to be established.

Objective: The purpose of this study was to compare clinical outcomes between C-PEN and cervical epidural steroid injection (C-ESI).

Study Design: Randomized control study.

Setting: University hospital center.

Methods: Eighty patients with neck pain from single level cervical disease with and without radiculopathy were included in this study. Patients were randomly assigned into 2 groups: C-PEN or C-ESI. Clinical outcomes were assessed according to Neck Disability Index (NDI) score and Visual Analog Scale (VAS) score for arm pain until 12 months after treatment.

Results: All C-PEN and C-ESI groups showed better NDI recovery and greater reduction in VAS score at postoperative 6 months (P < 0.001). The C-PEN group demonstrated better NDI score at postoperative 6 months than the C-ESI group (P = 0.014), while there were no differences at 2, 4, and 12 months. Additionally, the C-PEN group showed lower VAS scores at all follow-up intervals compared to the C-ESI group (P < 0.050). Symptom relief was sustained for a significantly longer duration in the C-PEN group than in the C-ESI group (23.4 vs. 20.5 weeks, P < 0.001).

Limitations: The follow-up period was relatively short with a small sample size, and the grade of cervical disc disease, root compression, and disc degeneration grade were could not considered in this study.

Conclusions: C-PEN was superior to C-ESI in terms of better NDI recovery (at 6 months) and greater reduction in VAS score (until 12 months) in treating single level cervical disc herniation. Better outcomes with C-PEN may have been achieved via a more localized selective block in the epidural space closer to the dorsal root ganglion and ventral aspect of the nerve root.

Key words: Cervical, cervical disc disease, pain management, percutaneous epidural neuroplasty, percutaneous adhesiolysis, epidural steroid injection

Pain Physician 2016; 19:39-47

eck pain is common in the general population, it is disabling, and it is costly. The lifetime prevalence of neck pain has been reported to range from 26% to 71%, with 12-month prevalence

estimates ranging from 30% to 50% (1-5). Neck and upper extremity pain as well as headaches may stem from a number of structures including cervical intervertebral discs, cervical facet joints, atlanto-axial and atlanto-occipital joints, ligaments, fascia, muscles, and nerve root dura capable of transmitting pain (5). In a study by Yin and Bogduk (6), the prevalence of discogenic pain among the study's patients was 16%, the prevalence of zygapophysial joint pain was 55%, and the prevalence of lateral atlanto-axial joint pain was 9%. Yet most causes of neck pain involve multiple pathologies, as various studies have demonstrated. In such studies, discogenic pain without zygapophysial joint pain was observed in 20% of the patients with neck pain, whereas both a symptomatic disc and a symptomatic zygapophysial joint were identified in the same segment in 41% of patients (6,7). In cervical radicular pain, however, it is assumed that mechanical compression, nerve root irritation, and/or neurotoxicity are involved (8-11).

Various treatment modalities, including cervical epidural steroid injections (ESI) (1,5,12-14), physiotherapy and a cervical collar (15), surgical treatment (16), as well as percutaneous cervical nucleoplasty (17), have been used to treat cervical radicular pain, and all of these treatment options have been shown to produce moderate to good clinical results. Among these treatments, ESI is commonly performed to manage chronic neck pain (1,12,13). Cervical ESI has been used to treat radicular pain from herniated discs, spinal stenosis, chemical discs, chronic pain secondary to post-cervical surgery syndrome, and chronic neck pain of discogenic origin (5). However, evidence for the use of cervical ESI has been the subject of some debate, and at best has shown only moderate success in managing cervical radiculopathy (with motor or sensory disturbance). No evidence is available for its use in the management of axial neck pain, post-surgery syndrome, or discogenic pain (5,12,13,18).

Cervical percutaneous epidural neuroplasty (PEN) was derived from lumbar PEN and has been applied as a treatment option for cervical disc herniation (19-22). PEN is considered to be more effective than non-selective ESI, owing not only to adhesiolysis, but also to a more localized selective block in the epidural space closer to the dorsal root ganglion and ventral aspect of the nerve root. However, to the best of the present authors' knowledge, studies have yet to compare the effectiveness of PEN and ESI for the treatment of cervical disc herniation. Herein, this randomized controlled study was performed to compare the clinical outcomes of cervical PEN and ESI for the treatment of single level cervical disc herniation.

METHODS

Patients

This clinical trial was designed as a single center, randomized, single-blind, and comparative controlled clinical trial, and was conducted from April 2011 to January 2012 after gaining institutional review board approval. A total of 80 patients with single cervical disc disease were included in this study, and they were randomly assigned to either of 2 treatment groups: the cervical PEN (C-PEN) (40 cases) or cervical ESI (C-ESI) (40 cases) group. Inclusion criteria for this study were patients exhibiting symptoms of axial neck pain with or without unilateral radicular pain, cervical disc herniations with concordant radicular pain confirmed by magnetic resonance imaging (MRI), and a visual analogue scale (VAS, 0 - 10) score of 6 or more after receiving appropriate conservative treatment for at least 4 weeks in the form of medication and/or physiotherapy. Exclusion criteria were patients exhibiting a lack of correlation between radicular symptoms and the level of disc herniation on MRI, zygapophysial joint pain, prior spinal surgery, clinical signs of spinal cord compression, bleeding tendency, instability, spondylolisthesis, spinal canal stenosis, ossification of a longitudinal ligament and other traumatic injuries, as well as associated somatic, psychiatric disease, or an underlying systemic disease.

Surgical Procedures

Cervical PEN was performed as previously described by Viesca et al (20). The patient was placed in the prone position on a fluoroscopic table and an 18-gauge puncture needle (RX Epidural Needles - Coudé®, Epimed International Inc.) was placed at vertebral level C7-T1 or T1-T2 under local anesthesia and advanced to the cervical epidural space using the loss of resistance technique (23). Epidurography was performed to confirm the filling defects and the needle position, and a specialized epidural catheter (VERSA-KATH®, Epimed International Inc.) was placed directly into the herniated disc level under fluoroscopic control. Next, 2 to 3 mL of a nonionic contrast (IOBRIX®, ACCUZEN, Seoul, Korea) was injected. After confirming the proper position of the catheter tip, hyaluronidase in preservative-free normal saline was injected (Fig. 1A). An additional small amount of dye was injected to check for analysis of adhesion, and then 5 mL of a mixture of 0.2% ropivacaine plus 5 mg of dexamethasone was administered slowly.

C-ESI was performed through the needle entry at

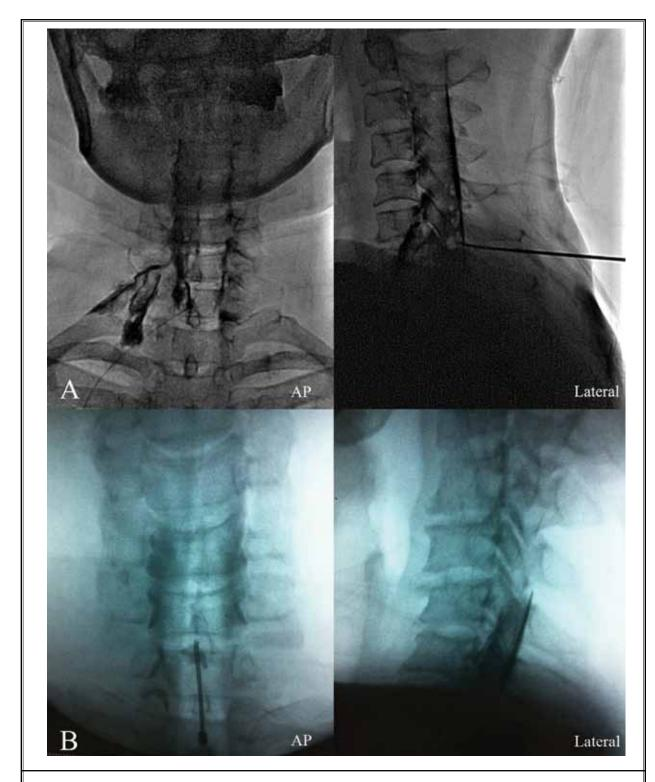

Fig. 1. (A) Epidurography pattern of cervical percutaneous epidural neuroplasty: More localized selective block in the epidural space closer to the dorsal root ganglion and ventral aspect of the nerve root. This case showed the diffusion of contrast dye to nerve root with dorsal aspect of epidural space. (B) Epidurography pattern of cervical epidural steroid injection: bilaterally diffuse non-selective block in the epidural space closer to the dorsal aspect of the spinal canal.

the C7-T1 level with patients in the prone position on a fluoroscopic table (Fig. 1B). A spinal needle was placed into the "straight line" of the spinous processes using the loss of resistance technique under lateral fluoroscopic guidance. After the needle was in place, 3 to 5 mL of a non-ionic contrast was injected to perform an epidurogram, and then, 5 mL of a mixture of 0.2% ropivacaine plus 5 mg of dexamethasone was administered slowly.

During the all procedures, cervical loculation was prevented by flexion rotation of the neck. The loculation of contrast in a small area was avoided, because this can significantly increase the pressure in the epidural space, and can compromise the already tenuous arterial blood supply to the spinal cord (23,24). The patients were educated about a neural flossing exercise to increase its effectiveness (23).

Clinical Assessment

All patients completed 6 months of follow-up, consisting of a medical interview with a physician and pain assessment by a pain-specialist nurse. Both were blinded to the patients' group assignments. Neck disability index (NDI) score was determined for each patient using a self-administrated questionnaire, which has been shown to be reliable, valid, and sensitive. NDI was used to measure neck-related disabilities, including pain intensity and headache, as well as the ability

to perform activities including personal care, lifting, reading, concentrating, working, driving, sleeping, and participating in recreational activities (25). NDI was score calculated as the summation of scores for each of the 10 items above, which ranged from 0 (no activity limitation) to 5 (major activity limitation). In addition, outcomes in relation to arm pain were evaluated using VAS (arm) that ranged from 0 (no pain) to 10 (worst pain imaginable), from which the patient selected the number most representative of their pain. The evaluation was performed before the procedure, and at 2, 4, 6, and 12 months postoperatively.

Statistical Analysis

We used Student's t-test and the chi-square test to compare clinical outcomes of C-PEN and C-ESI. All statistical analyses were performed using SPSS software version (SPSS Inc., Chicago, IL, USA), and statistical significance was defined as P < 0.05.

RESULTS

Demographics

The demographic data of the patients are summarized in Table 1. Both the C-PEN group and C-ESI group were composed of 40 patients (20 men and 20 women). Average age, height, and weight were 56.7 years old, 163.4 cm, and 65.9 kg in the C-PEN group,

Table 1. Demographic data of patients who underwent either PEN or ESI for cervical disc disease.

	Cervical PEN Group	Cervical ESI Group	P-value	
Male/Female	20/20	20/20	1.000	
Age (years)	56.7 ± 10.5 [35 – 88]	53.5 ± 7.6 [42 – 76]	0.123	
Height (cm)	163.4 ± 7.5 [152 – 176]	162.5 ± 6.0 [151 – 177]	0.556	
Weight (kg)	65.9 ± 8.4 [51 – 84]	66.7 ± 8.7 [52 – 82]	0.675	
Symptom Duration (week)	10.7 ± 4.8 [0.4 – 17.6]	10.8 ± 5.0 [0.4 – 10.8]	0.927	
Symptom Characteristics				
Posterior Neck Pain (PNP)	20	14	0.175	
PNP + Radiculopathy	20	26		
Lesion Level			0.844	
C3/4	5	7		
C4/5	10	10		
C5/6	14	12		
C6/7	9	7		
C7/T1	2	4		
Neck Disability Index	27.6 ± 3.5 [21 – 34]	27.9 ± 3.8 [21 – 36]	0.715	
Visual Analog Scale (Arm)	7.8 ± 1.1 [6 – 10]	7.8 ± 1.0 [6 – 11]	1.000	

Data are reported as Mean ± Standard deviation [Minimum – Maximum]

and 53.5 years old, 162.5 cm, and 66.7 kg in the C-ESI group (P = 0.123, 0.556, 0.675, respectively). Symptom duration was not statistically different between the 2 groups (10.7 weeks in the C-PEN group vs. 10.8 weeks in the C-ESI group, P = 0.927), and preoperative symptoms were similar (20 cases with only posterior neck pain [PNP] and 20 cases with PNP + radiculopathy among the C-PEN group; 14 cases with only PNP and 26 cases with PNP + radiculopathy among the C-ESI group [P =0.175]). The involved level of disc displacement was also not different between the 2 groups (5 cases at C3/4, 10 cases at C4/5, 14 cases at C5/6, 9 cases at C6/7, and 2 cases at C7/T1 in the C-PEN group; and 7 cases at C3/4, 10 cases at C4/5, 12 cases at C5/6, 7 cases at C6/7, and 4 cases at C7/T1 in the C-ESI group; P = 0.844). Follow-up was completed at 6 months, except for 7 patients (3

patients in C-PEN group and 4 patients in C-ESI group) who had not completed follow-up at 12 months.

Clinical Results

The clinical results are summarized in Figs. 2 and 3. Mean NDI scores for the C-PEN and C-ESI groups, respectively, were 27.6 and 27.9 (P=0.715) preoperatively, 13.0 and 13.6 (P=0.237) after 2 months, 11.6 and 12.6 (P=0.142) after 4 months, 11.0 and 13.3 (P=0.014) after 6 months, and 13.0 and 13.7 (P=0.372) after 12 months of follow-up (all P<0.001 compared to preoperative status, Fig. 2A). Mean VAS (arm) scores for the C-PEN and C-ESI groups, respectively, were 7.8 and 7.8 (P=1.000) preoperatively, 3.2 and 3.7 (P=0.019) after 2 months, 2.6 and 3.3 (P=0.019) after 4 months, 2.7 and 3.5 (P=0.033) after 6 months, and 3.1 and 3.6

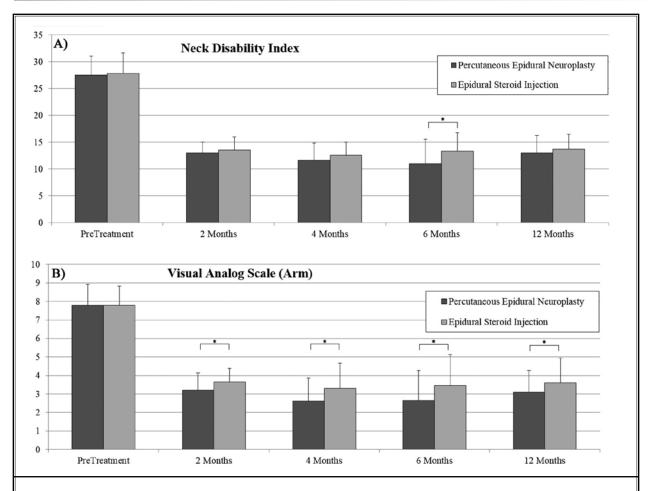

Fig. 2. (A) Comparison of NDI score between cervical PEN and ESI checked before the procedure and at 2, 4, 6, and 12 months after treatment: * A statistical difference (P < 0.05) was observed only at 6 months after treatment. (B) Comparison of VAS (arm) score between cervical PEN and ESI checked before the procedure until 12 months after treatment: * A statistical difference (P < 0.05) was observed for all follow-up periods.

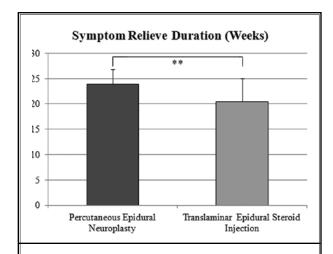

Fig. 3. The duration of symptom relief (tolerable pain without limitations in daily activities) was longer in the cervical PEN group compared to the cervical ESI group, ** P < 0.001.

(P=0.046) after 12 months of follow-up (all P<0.001 compared to preoperative status, Fig. 2B). NDI score was only significantly different between the C-PEN and C-ESI groups at postoperative 6 months, while VAS (arm) scores were uniformly lower in the C-PEN group at all follow-up periods up to 12 months. Symptom relief was sustained for a significantly longer duration in the C-PEN group than in the C-ESI group (23.4 weeks vs. 20.5 weeks, P<0.001). No complications were noted in either group.

Discussion

Epidural steroid injections have been commonly used in conservative treatment for neck pain and/or radiculopathy. Epidural injections have been utilized to deliver anti-inflammatory medicine in an effort to decrease inflammation at nerve roots, and provide satisfactory pain relief of a permanent or temporary nature for several months. In the literature, pathophysiologic and observational studies support the use of C-ESI in the management of cervical disc herniation and spondylotic stenosis (14). However, according to a systemic review by Benyamin et al (5), the indications for the use of this treatment in managing chronic neck and upper extremity pain are based on Level II-1 evidence (evidence obtained from well-designed controlled trials without randomization)

C-ESI may be administered via translaminar or transforaminal approaches. Translaminar injection is relatively easy to perform, but is administered as a nonselective procedure into the epidural space. A transforaminal approach allows for a diagnostic block to identify the affected level, providing useful information for future surgery in the event it becomes necessary. Good evidence supports the use of cervical transforaminal ESI, and reliable pain relief has been demonstrated for up to one year or longer in some studies (27). However, the complications are well known, and some of them can be devastating. Most complications of cervical transforaminal ESI, including headaches, transient neurologic deficits, hypersensitivity reaction, vasovagal reaction, or incident of transient global amnesia, are generally transient (28). Some patients, however, may experience more serious adverse events, consisting of vertebrobasilar brain infarcts, cervical spinal cord infarcts, spinal anesthesias, transient ischemic attacks, seizures, spinal cord edemas, brainstem edema with herniation or with reversible ischemic neurologic deficit, cortical blindness due to air embolus, cervical epidural hematoma, paraspinal hematoma, or peripheral neurapraxia (29). Hence, pain physicians urge caution before proceeding with cervical transforaminal ESI.

Recently, C-PEN, derived from lumbar PEN, has been applied as a treatment option for cervical disc herniation (19-21). Recent decades have seen tremendous progress in the understanding of neural pathways and the type and extent of tissue involvement in back pain (20). This in turn has stimulated the development of new treatment techniques for epidural decompressive neuroplasty or lysis of adhesions. It is natural for connective tissue or any kind of tissue to form fibrous tissue as part of the process that takes place after disruption of intact milieu, and tissues surrounding neural structures behave in the same fashion (20). Nerve roots can become entrapped by scar tissue and subjected to continuous pressure. Kuslich et al (30) concluded that pain at a nerve root entrapped by scar tissue might be associated with fixation of the affected nerve root, thus making it more susceptible to tension and compression. In the presence of scar tissue, changes in neural tissues can occur that can present as neck pain or radiculopathy (30). Not only postoperative scars (gross scar) but also spontaneous perineural adhesion (microscopic adhesion) may play a role in pain generation (31). The indications for C-PEN are broad and included cervicalgia or cervical radiculopathy of any of the following origins: failed neck surgery syndrome, cervical disc bulge with or without cervical radiculopathy, cervical radiculopathy of any other origin, epidural fibrosis, and spinal stenosis (20). Unfortunately, studies have yet

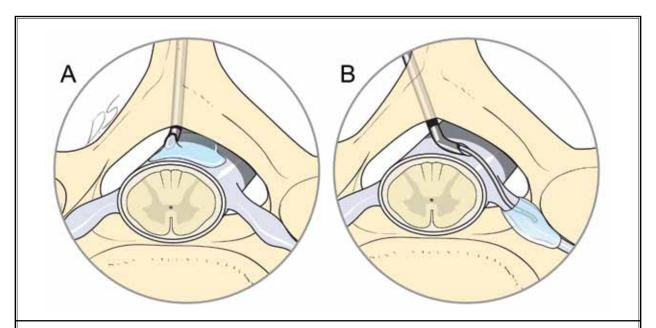

Fig. 4. The illustration demonstrated more ventral and more localized drug delivery in cervical percutaneous epidural neuroplasty by using a Racz catheter. (A) Drug delivery usually localized to the dorsal side in cervical epidural steroid injections, but (B) the drug diffused from the dorsal to ventral side with the use of a Racz catheter in cervical percutaneous epidural neuroplasty.

to demonstrate the efficacy of C-PEN in single level disc disease, and hence, as a randomized controlled study comparing clinical outcomes between C-PEN and cervical translaminar ESI in single level disc disease, the present study is quite meaningful.

The PEN procedure is considered to be more effective than ESI as it comprises a more localized selective block in the epidural space placed closer to the dorsal root ganglion and ventral aspect of the nerve root, between the nerve and the disc herniated particle where the micro-adhesion by the inflamed nerve was suspected (Fig. 4). The authors considered that microadhesion by discal irritation with inflamed nerve is present and this microadhesion could remove by mechanical adhesiolysis (catheter indwelling), chemical adhesiolysis (hyaluronidase), and hydrostatic adhesiolysis (radio-opaque dye and saline). We added this explanation. This aspect was discerned to be related with our clinical data for cervical PEN and ESI. In the present study, NDI and VAS (arm) scores for the C-PEN and C-ESI groups significantly improved from those preoperatively. Additionally, a statistical difference in NDI score between C-PEN and C-ESI was observed only at 6 months after treatment, while statistical differences in VAS (arm) scores between the 2 groups were observed for all follow-up periods up to 12 months after treatment. The more favorable

results for C-PEN were discerned to have derived from the more anatomically localized selective block in the epidural space placed closer to the dorsal root ganglion and ventral aspect of the nerve root compared to ESI. As well, by more selective targeting of lesions, symptom relief was also maintained for a longer duration in the C-PEN group than in the C-ESI group. Although, no previous study has explicitly compared the effectiveness of C-PEN and C-ESI, similar results were observed in a previous study by Huston (14) which compared cervical interlaminar versus transforaminal ESI. This previous study reviewed the efficacy, complications, side-effects, and techniques for interlaminar and transforaminal C-ESIs, and reported that cervical transforaminal ESI was more effective than interlaminar ESI based upon the accurate delivery of medication to the site of pathology, stressing the need for future prospective, randomized controlled studies.

In interpreting the results of the present study, several limitations warrant consideration. First, the follow-up period was relatively short to examine the long-term effects of C-PEN and C-ESI. Second, this report comprised a relatively small sample size. As only patients with single level disc disease were included, grade of cervical disc disease, such as the degree of root compression by cervical disease or disc degeneration grade, was not evalu-

www.painphysicianjournal.com 45

ated in this study. Indeed, all pain charts were collected by the pain-specialist nurse using the result of pain pattern, provocating and relieving factor, MRIs, but the discogenic pain was not definitively diagnosed without discography, which is an invasive technique with a high false positive rate. And C-PEN as the authors described does not exactly correspond to the terms of adhesiolysis, although we tried to treat the contrast filling defects. Despite these limitations, this study is the first to evaluate the efficacies of C-PEN and C-ESI among single level cervical disc disease patients as a comparative randomized control study. Additionally, the results of this study suggest the potential use of C-PEN as another treatment strategy in cervical disc disease. In the near future, larger-scale multi-center studies with longer follow-up durations are required to elucidate the true differences between C-PEN and C-ESI in patients with cervical disc degeneration, one study of which has been undertaken by our study group.

Conclusion

C-PEN in treating single level cervical disc herniation was superior to C-ESI in terms of better NDI recovery and greater reduction in VAS score. Better outcomes with C-PEN may have been achieved via a more localized treatment with a selective block in the epidural space closer to the dorsal root ganglion and ventral aspect of the nerve root.

Acknowledgments

This work was supported by the Industrial R&D program of MOTIE/KEIT (10043086).

The authors would like to thank Dong-Su Jang, MFA (Medical Illustrator, Medical Research Support Section, Yonsei University College of Medicine, Seoul, Korea) for his help with the illustrations.

REFERENCES

- 1 Peloso PM, Gross AR, Haines TA, Trinh K, Goldsmith CH, Aker P. Medicinal and injection therapies for mechanical neck disorders: A Cochrane systematic review. J Rheumatol 2006; 33:957-967.
- 2 Côté P, Cassidy JD, Carroll LJ, Kristman V. The annual incidence and course of neck pain in the general population: A population-based cohort study. *Pain* 2004; 112:267-273.
- 3 Enthoven P, Skargren E, Oberg B. Clinical course in patients seeking primary care for back or neck pain: A prospective 5-year follow-up of outcome and health care consumption with subgroup analysis. Spine (Phila Pa 1976) 2004; 29:2458-2465.
- 4 Hogg-Johnson S, van der Velde G, Carroll LJ, Holm LW, Cassidy JD, Guzman J, Côté P, Haldeman S, Ammendolia C, Carragee E, Hurwitz E, Nordin M, Peloso P. The burden and determinants of neck pain in the general population: Results of the Bone and Joint Decade 2000-2010 Task Force on Neck Pain and Its Associated Disorders. Spine (Phila Pa 1976) 2008; 33:S39-S51.
- Benyamin RM, Singh V, Parr AT, Conn A, Diwan S, Abdi S. Systematic review of the effectiveness of cervical epidurals in the management of chronic neck pain. Pain Physician 2009; 12:137-157.

- 6 Yin W, Bogduk N. The nature of neck pain in a private pain clinic in the United States. *Pain Med* 2008; 9:196-203.
- Manchukonda R, Manchikanti KN, Cash KA, Pampati V, Manchikanti L. Facet joint pain in chronic spinal pain: An evaluation of prevalence and false-positive rate of diagnostic blocks. J Spinal Disord Tech 2007; 20:539-545.
- 8 Kang JD, Georgescu HI, McIntyre-Larkin L, Stefanovic-Racic M, Evans CH. Herniated cervical intervertebral discs spontaneously produce matrix metalloproteinases, nitric oxide, interleukin-6, and prostaglandin E2. Spine (Phila Pa 1976) 1995; 20:2373-2378.
- 9 Kang JD, Bohlman HH. Current concepts review: Evaluation and treatment of cervical spondylotic myelography. Pittsburgh Ortho J 1994; 5:14-25.
- Sugiura A, Ohtori S, Yamashita M, Inoue G, Yamauchi K, Koshi T, Suzuki M, Norimoto M, Orita S, Eguchi Y, Takahashi Y, Watanabe TS, Ochiai N, Takaso M, Takahashi K. Existence of nerve growth factor receptors, tyrosine kinase a and p75 neurotrophin receptors in intervertebral discs and on dorsal root ganglion neurons innervating intervertebral discs in rats. Spine (Phila Pa 1976) 2008; 33:2047-2051.
- 11 Yamashita M, Ohtori S, Koshi T, Inoue G, 17

- Yamauchi K, Suzuki M, Takahashi K. Tumor necrosis factor-alpha in the nucleus pulposus mediates radicular pain, but not increase of inflammatory peptide, associated with nerve damage in mice. Spine (Phila Pa 1976) 2008; 33:1836-1842.
- Mangar D, Thomas PB. Epidural steroid injections in the treatment of cervical and lumbar pain syndromes. Reg Anesth 1991; 16:246.
- 13 Shulman M. Treatment of neck pain with cervical epidural steroid injection. Reg Anesth 1986; 11:92-94.
- 14 Huston CW. Cervical epidural steroid injections in the management of cervical radiculitis: Interlaminar versus transforaminal. A review. Curr Rev Musculoskelet Med 2009; 2:30-42.
- Kuijper B, Tans JT, Beelen A, Nollet F, de Visser M. Cervical collar or physiotherapy versus wait and see policy for recent onset cervical radiculopathy: Randomised trial. BMJ 2009; 339:b3883.
- Oh CH, Kim DY, Ji GY, Kim YJ, Yoon SH, Hyun D, Kim EY, Park H, Park HC. Cervical arthroplasty for moderate to severe disc degeneration: Clinical and radiological assessments after a minimum follow-up of 18 months: Pfirrmann grade and cervical arthroplasty. Yonsei Med J 2014; 55:1072-1079.
- 7 Li J, Yan DL, Zhang ZH. Percutaneous

- cervical nucleoplasty in the treatment of cervical disc herniation. *Eur Spine J* 2008; 17:1664-1669.
- 18 Lee JW, Hwang SY, Lee GY, Lee E, Kang HS. Fluoroscopic cervical paramidline interlaminar epidural steroid injections for cervical radiculopathy: Effectiveness and outcome predictors. Skeletal Radiol 2014; 43:933-938.
- 19 Park EJ, Park SY, Lee SJ, Kim NS, Koh DY. Clinical outcomes of epidural neuroplasty for cervical disc herniation. J Korean Med Sci 2013; 28:461-465.
- 20 Viesca CO, Racz GB, Day MR. Special techniques in pain management: Lysis of adhesions. Anesthesiol Clin North America 2003; 21:745-766.
- 21 Talu GK, Erdine S. Complications of epidural neuroplasty: A retrospective evaluation. Neuromodulation 2003; 6:237-247.
- Lee F, Jamison DE, Hurley RW, Cohen SP. Epidural lysis of adhesions. Korean J Pain 2014; 27:3-15.
- 23 Racz GB, Heavner JE, Smith JP, Noe CE,

- Al-Kaisy A, Matsumoto T, Lee SC, Nagy L. Epidural lysis of adhesions and percutaneous neuroplasty. In: Racz GB, Noe CE (eds). *Pain and Treatment*. InTech, 2014, DOI:10.5772/58753.
- 24 Racz GB, Heavner JE. Complications associated with lysis of epidural adhesions and epiduroscopy. In: Neal JM, Rathmell JP (eds). Complications in Regional Anesthesia & Pain Medicine. Saunders Elsevier, Philadelphia, 2007, pp 301-311.
- Hoving JL, O'Leary EF, Niere KR, Green S, Buchbinder R. Validity of the neck disability index, Northwick Park neck pain questionnaire, and problem elicitation technique for measuring disability associated with whiplash-associated disorders. Pain 2003; 102:273-281.
- 26 Cohen SP, Bicket MC, Jamison D, Wilkinson I, Rathmell JP. Epidural steroids: A comprehensive, evidencebased review. Reg Anesth Pain Med 2013; 38:175-200.
- 27 Landa J, Kim Y. Outcomes of interlami-

- nar and transforminal spinal injections. Bull NYU Hosp Jt Dis 2012; 70:6-10.
- 28 Ma DJ, Gilula LA, Riew KD. Complications of fluoroscopically guided extraforaminal cervical nerve blocks. An analysis of 1036 injections. *J Bone Joint Surg Am* 2005; 87:1025-1030.
- 29 Scanlon GC, Moeller-Betram T, Romanowsky SM, Wallace MS. Cervical tranforaminal epidural steroid injections: More dangerous than we think? Spine (Phila Pa 1976) 2007; 32:1249-1256.
- 30 Kuslich SD, Ulstrom CL, Michael CJ. The tissue origin of low back pain and sciatica. Orthop Clin North Am 1991; 22:181-187.
- 31 Cuéllar JM, Borges PM, Cuéllar VG, Yoo A, Scuderi GJ, Yeomans DC. Cytokine expression in the epidural space: A model of noncompressive disc herniation-induced inflammation. Spine (Phila Pa 1976) 2013; 38:17-23.

www.painphysicianjournal.com 47